Station 6

A) What is the name of operation ?

B) Mention four nerves liable for injury during this surgery ?

Station 9

Post Full down Rt. Arm pain and swelling ,,,

A) what's your Dx?

B) Mention two Specific complications

Station 8

A) Spot Diagnosis ?

B) Name of surgery ?

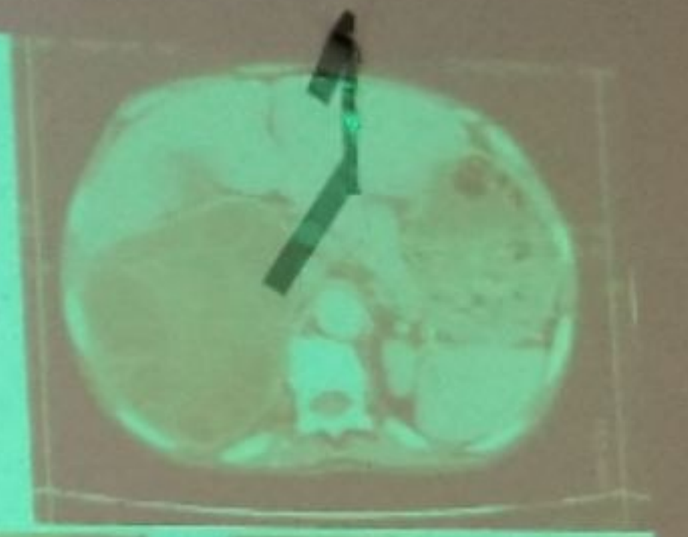

Station 7

A) Spot Diagnosis ?

B) What is your immediate management ?

Station 6

Pt. Post Blunt Trauma with Abdominal Pain

A)X-Ray Finding ?

B) What is your Management ?

Station 5

What are the name of these instruments?

A

B

C

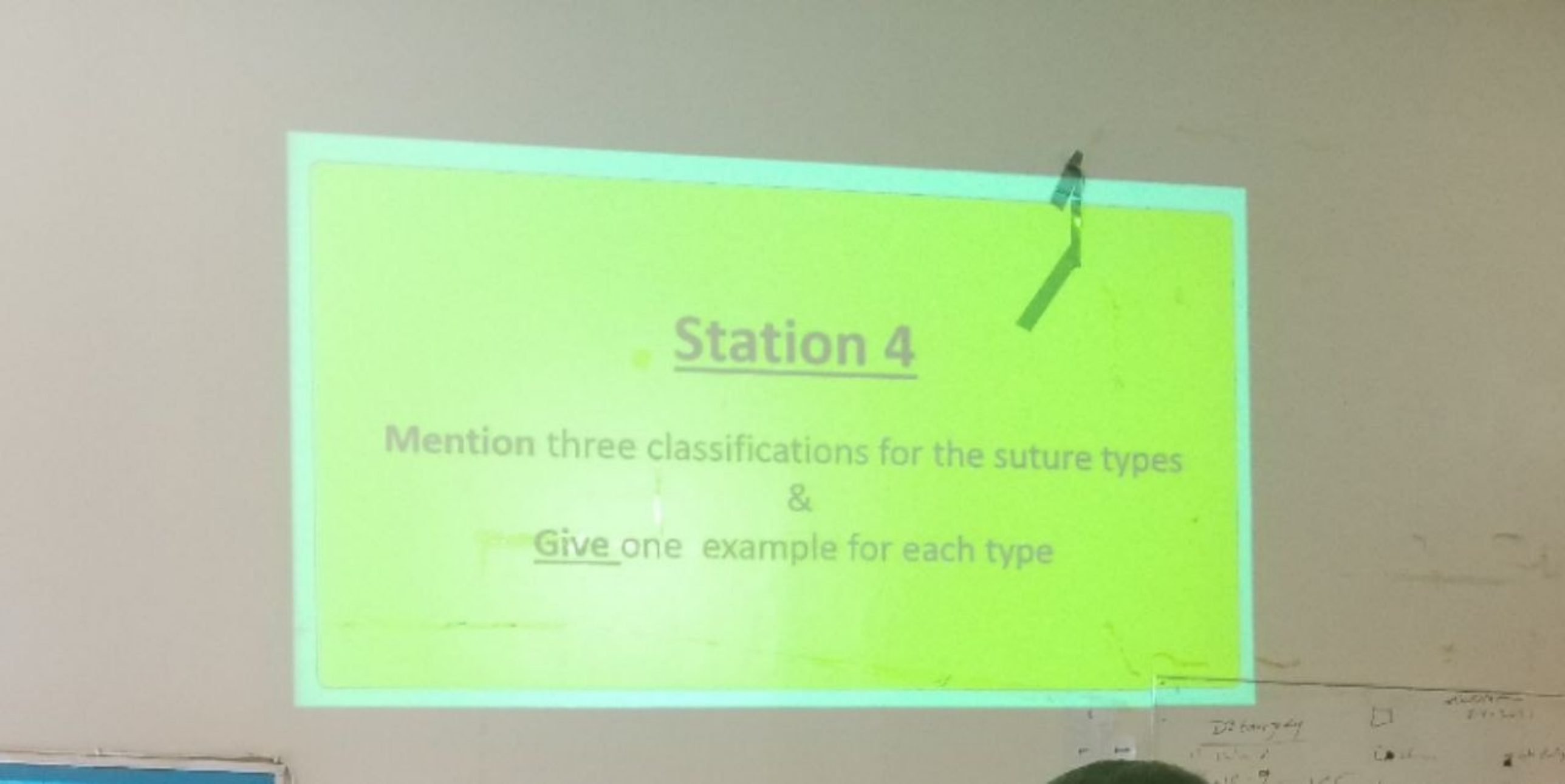
Station 4
Mention three classifications for the suture types
&
Give one example for each type

Station 3

A) What's the type of this stoma ?

B) Give 4 Late complication?

Station 2

Female pt. 25 years old Complaining of Pain started in the Rt. Iliac fossa pain win nausea , anorexia and fever.

She has Rt. iliac fossa tenderness only

WBC 20,000 with neutrophilia

A) Calculate The Alvarado Score?

B) Mention the other points of the score?

Station 1

A) Name of procedure?

B) Mention 2 complication for this procedure?

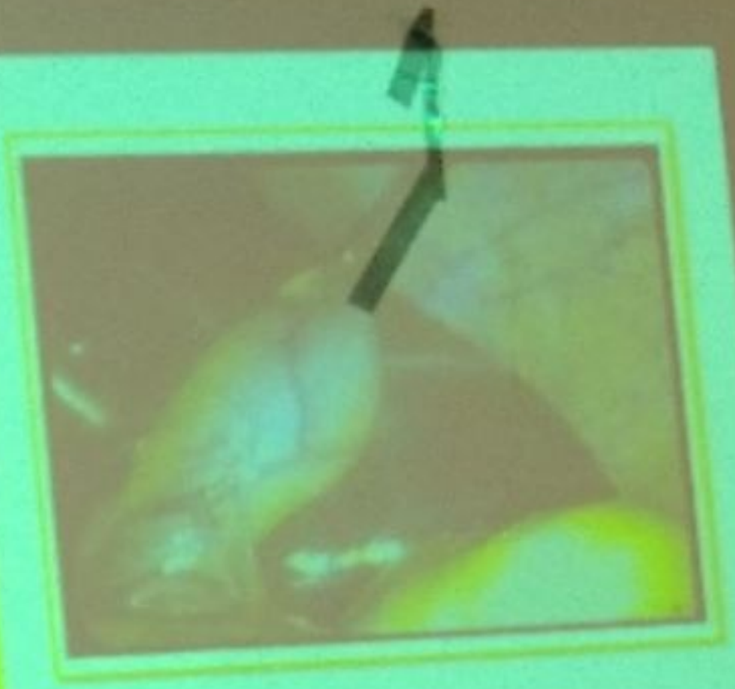

- gangrene its Type (dry)

- other types of
  - dry
  - moist

- Dinner fork deformity
Colles fracture

other fractures in osteoporosis

- intestinal obstruction.
- x-ray → Valvula conniventes
- first initial manggment.

. Raccon eye indicate anti cranial fossa basal skull fracture

. Subdrul hemorrhage

CT

Horner syndrome

Pancost tumor

- intestinal gangrene

- two causes - Strangulated hernia
- acute mes

exoptha mes

3 Signs.

Hypospidese

with classification

Endotracheal tube & Cuffed
other instrument used to
Secure airway.

. Raccon eye indicate anti cranial fossa
basal skull fracture
. subdral hemorrhage
CT. scan

Horner syndrome

Pancost tumor

- intestinal gangrene

- two causes - Strangulated hern
- acute mes.

exophthalmos

3 Signs.

Hypospidese

with classification

Endotracheal tube & cuffed
other instrumet used to
secure airway.

Station 10

Post abdominal Gunshot

A) What is the Type of Stoma?

B) Mention 3 important Specific complication?

Station 10

A boy Pot Full down Has Rt.
Upper Limb Pain And
Swelling?

A) What's Your Diagnosis ?

B) What's your management?

Station 7

A) What is this tube ?

B) B) Mention two indications for it ?

Station 7

Common Laparoscopic View

What are the name of these Structures?

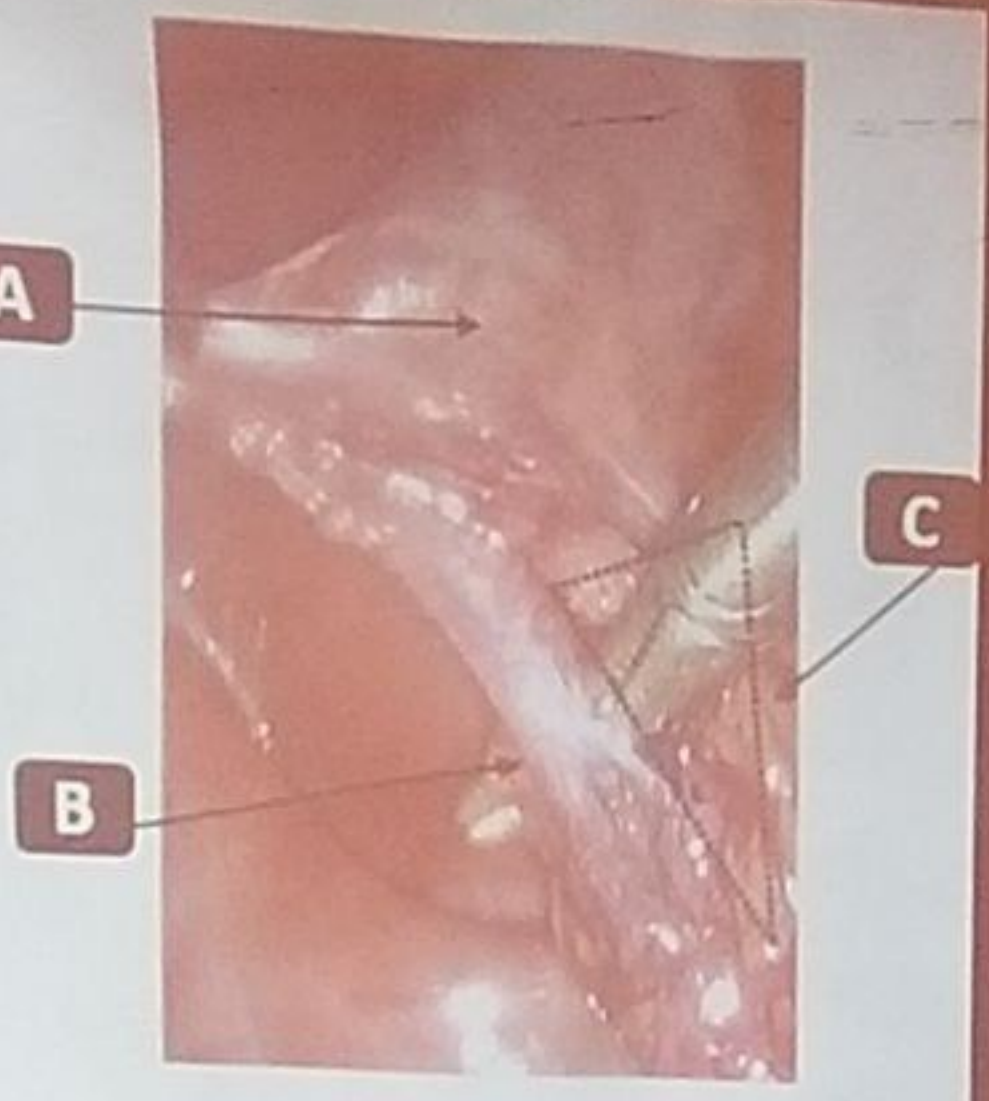

Station 6

A) Name of this study?

B) Finding?

Station 5

What are the name of these instruments?

A

C

B

Station 4

A) what is the normal Reading of CVP ?

B) Mention one important step after :

1. Central line insertion Or
2. Endotracheal Intubation Or
3. Chest Tube Insertion

Station 3

A) Name of this Study and Type of view

B) Identify (a & b)

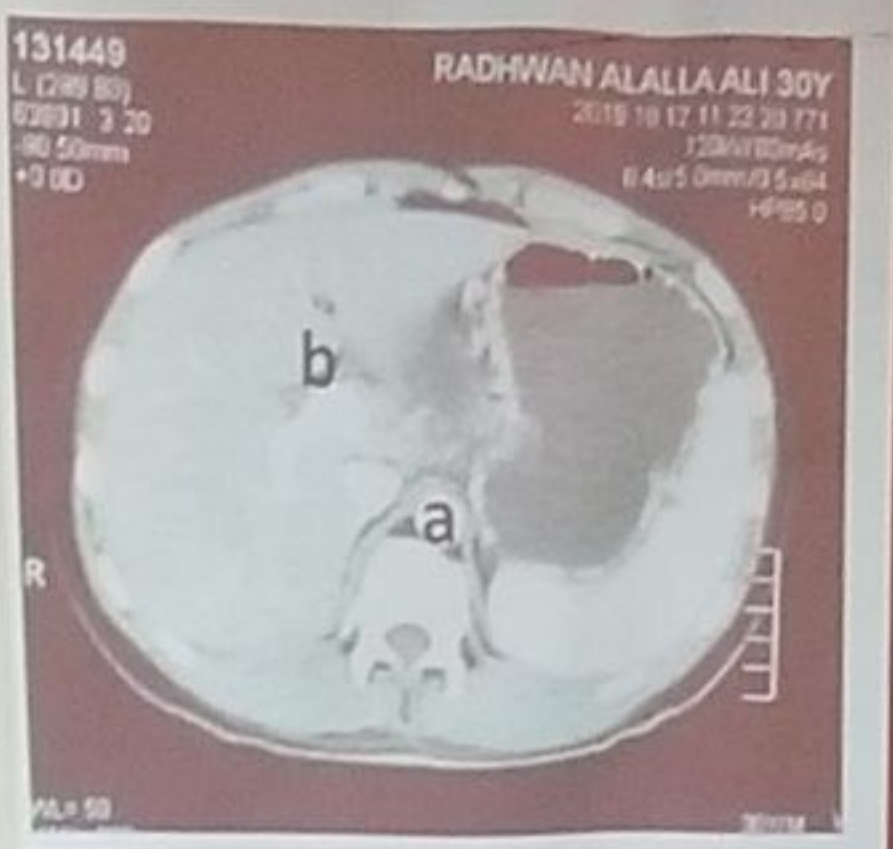

Station 1

A) Name of procedure?

B) Mention 2 complication for this procedure?

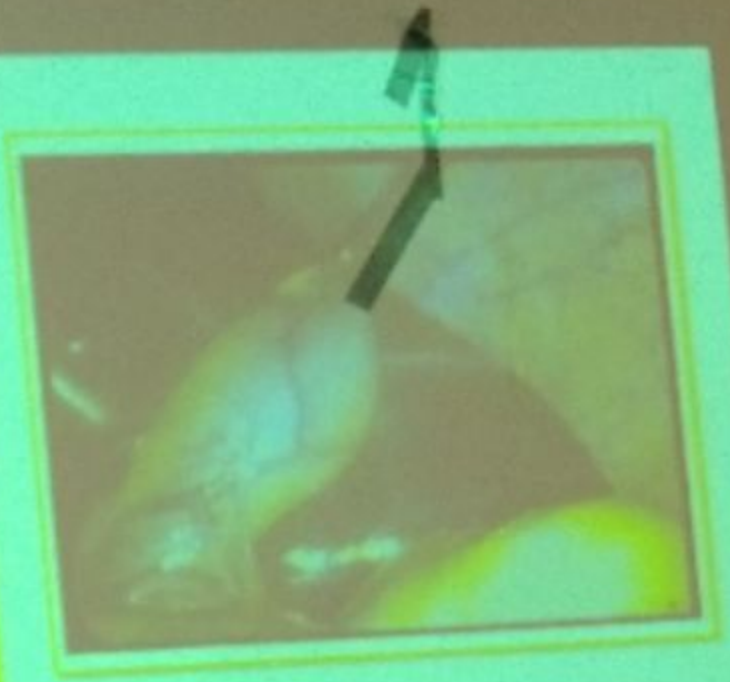

Station 2

Female pt. 25 years old Complaining of Pain started in the Rt. Iliac fossa pain win nausea , anorexia and fever.

She has Rt. iliac fossa tenderness only

WBC 20,000 with neutrophilia

A) Calculate The Alvarado Score?

B) Mention the other points of the score?

Station 3

A) What's the type of this stoma ?

B) Give 4 Late complication?

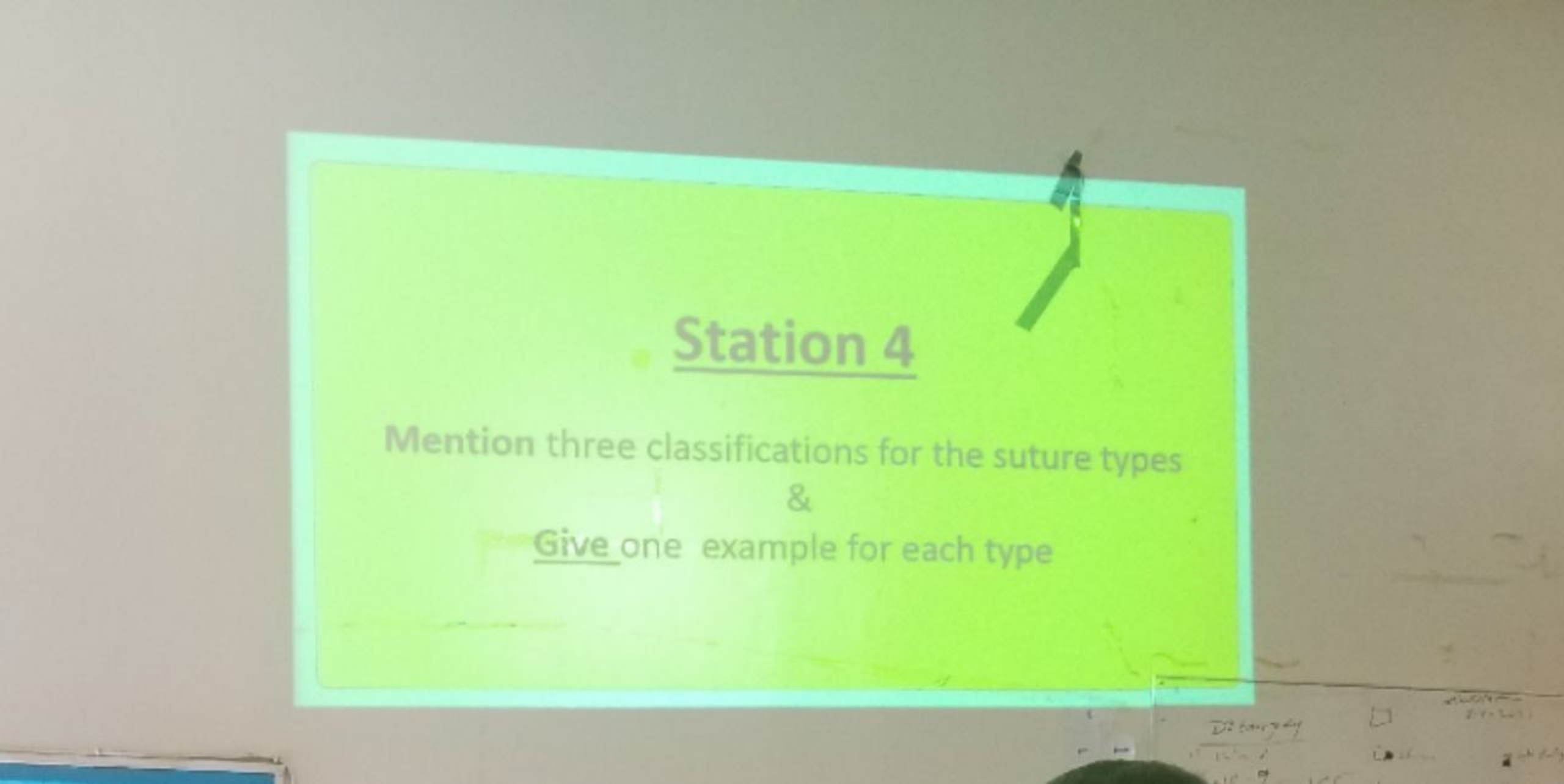
Station 4
Mention three classifications for the suture types
&
Give one example for each type

Station 5

What are the name of these instruments?

Station 6

Pt. Post Blunt Trauma with Abdominal Pain

A)X-Ray Finding ?

B) What is your Management ?

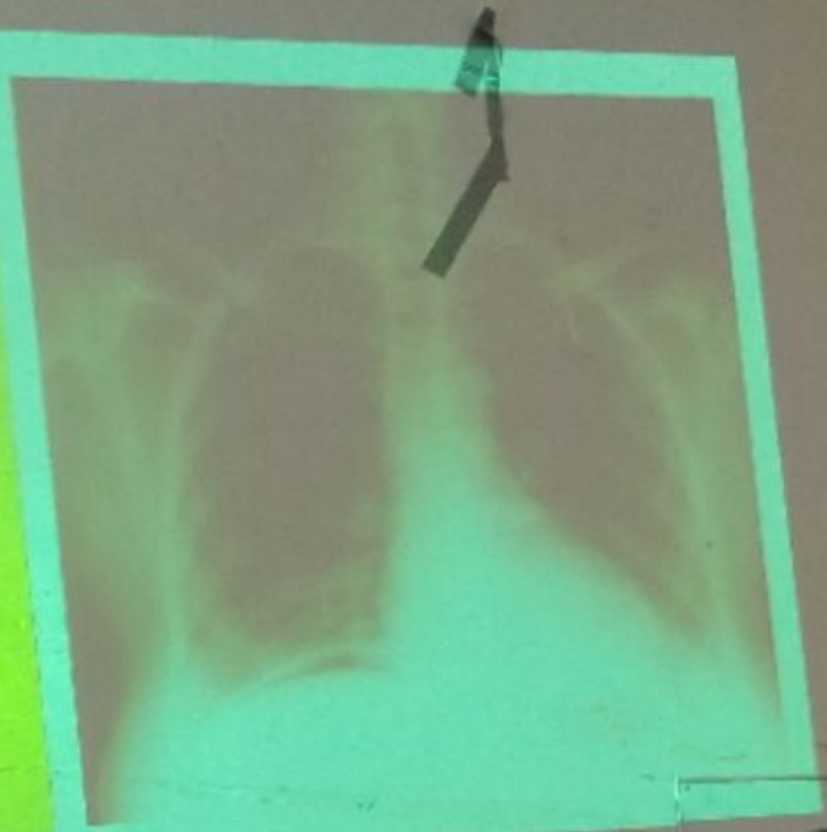

Station 7

A) Spot Diagnosis ?

B) What is your immediate management ?

Station 8

A) Spot Diagnosis ?

B) Name of surgery ?

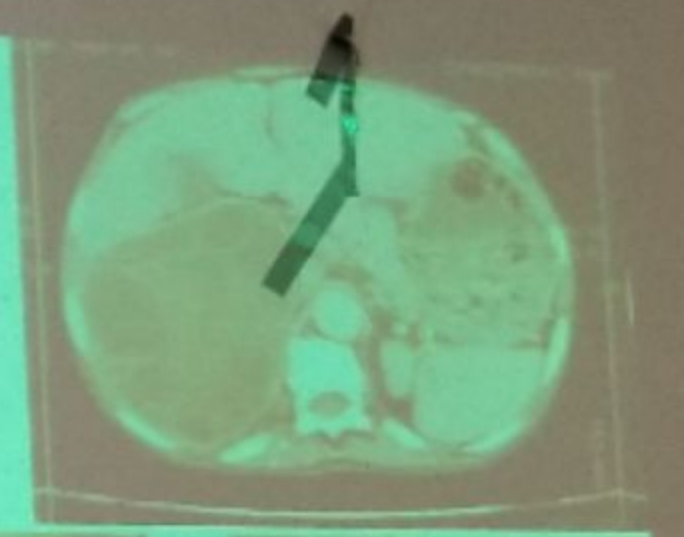

Station 9

Post Full down Rt. Arm pain and swelling ,,,

A) what's your Dx?

B) Mention two Specific complications

Intercostal Tube in Place

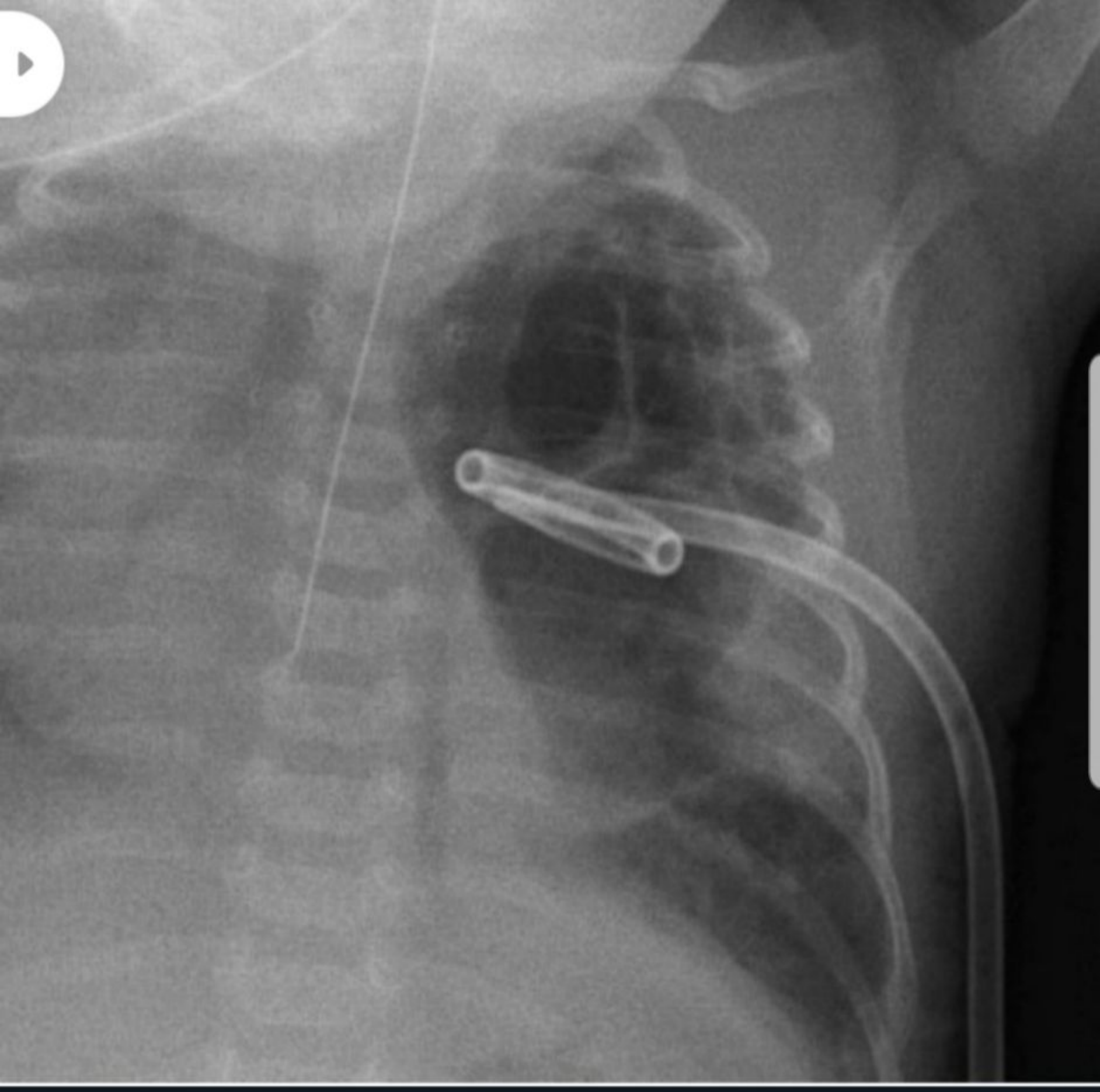

IC Tube in situ in Chest X-ray

IC Tube Connected to the Drain

IC Tube Placement

Intercostal (IC) Tube

Safe Traingle of IC Tube Insertion

Stomal Prolapse

Two-Piece Ostomy Bag

One-Piece Ostomy Bag

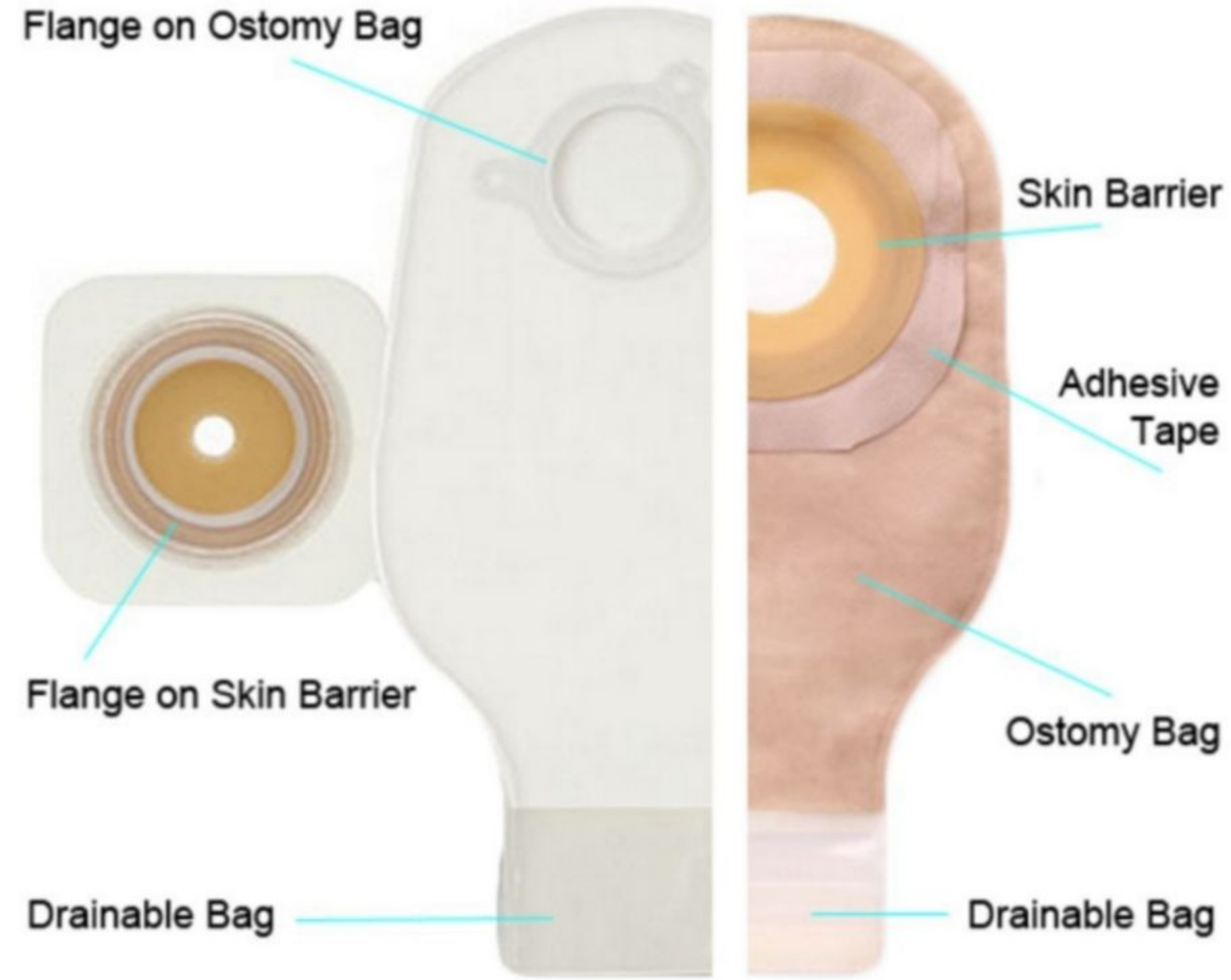

Colostomy Bag

Fecal Excoriation

Underwater Sealed Chest Drain

Necrosis

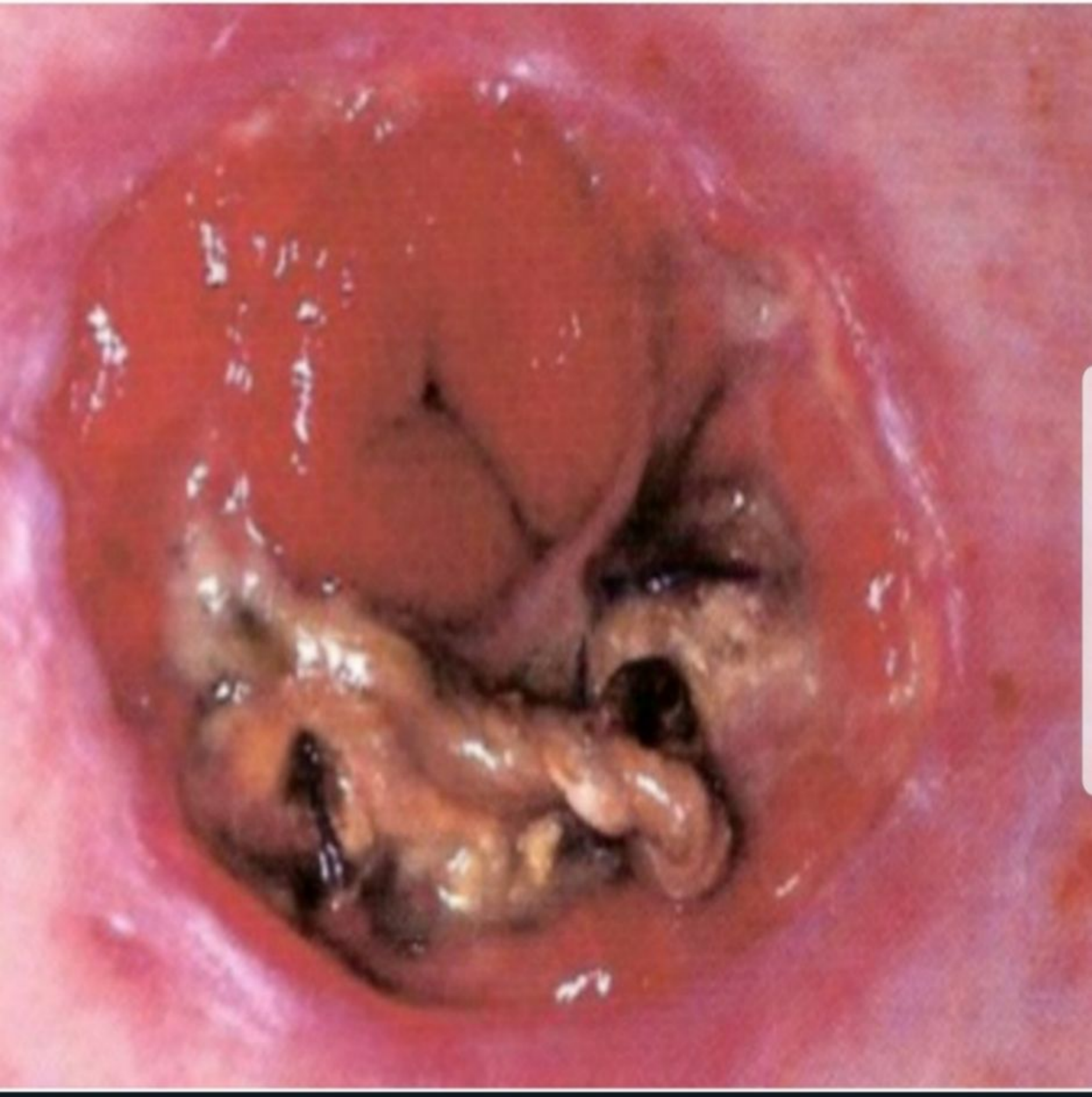

Mucocutaneous Seperation

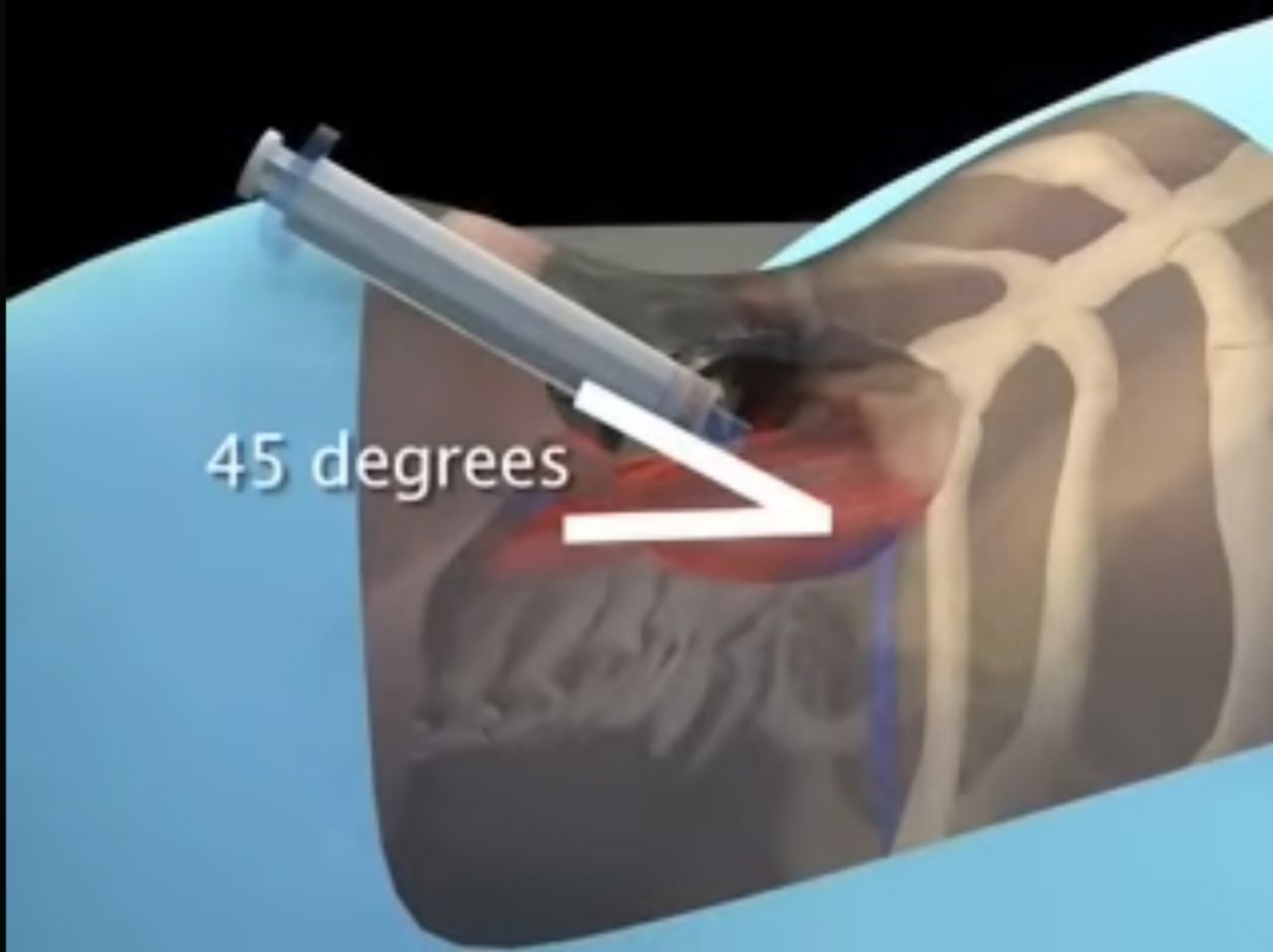
45 degrees

End Ileostomy

Loop Ileostomy

Sternal head
SCM muscle

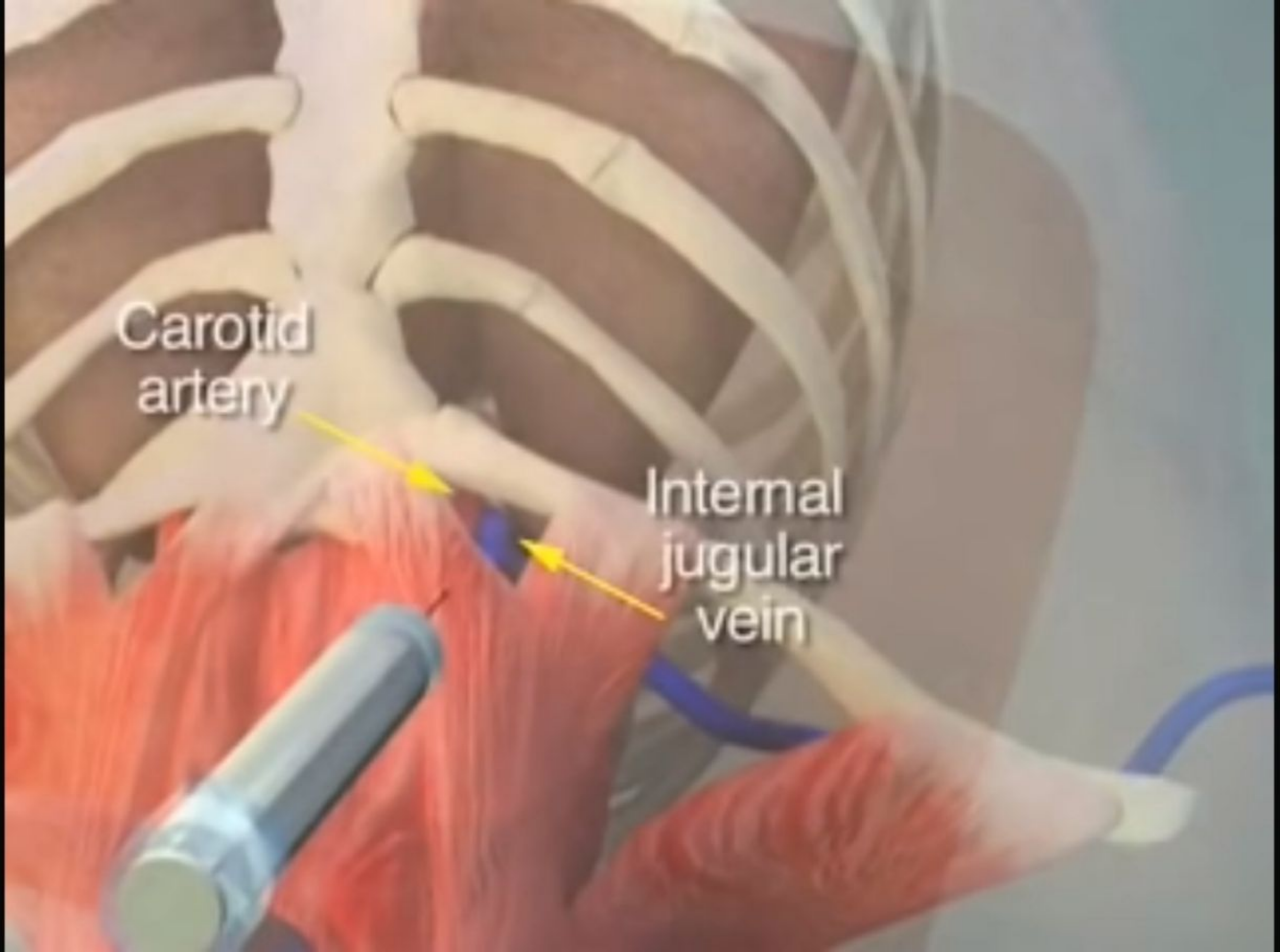
Carotid artery
Internal jugular vein

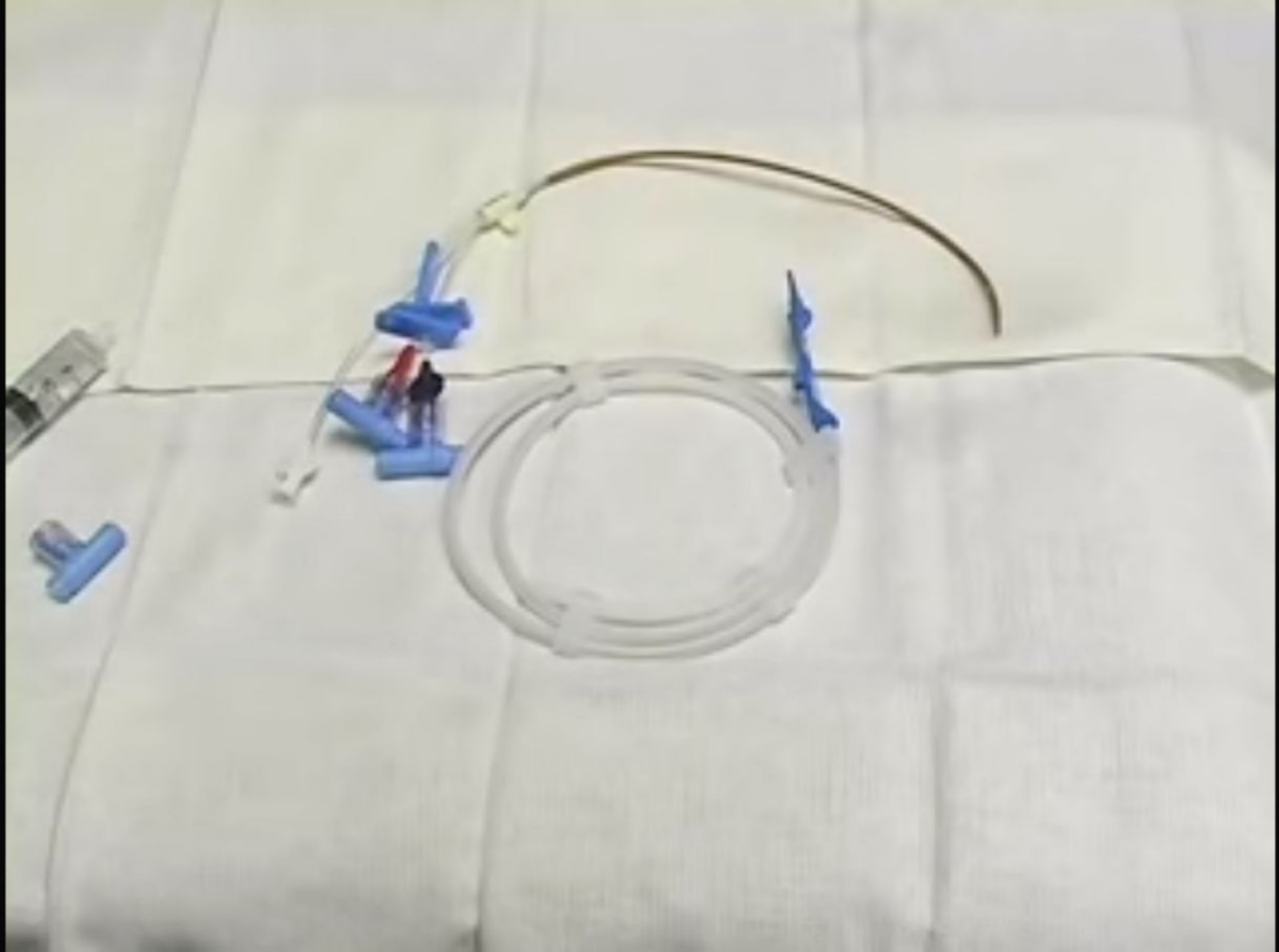

4-French 8-cm double lumen

5-French 8-cm triple lumen

7-French 20-cm triple lumen